



WORD SEARCH

Welcome [John](#) | [Logout](#)

### sella turcica

See all entries under [sella](#)

**sella turcica**, a transverse depression crossing the midline on the superior surface of the body of the sphenoid bone, and containing the hypophysis.



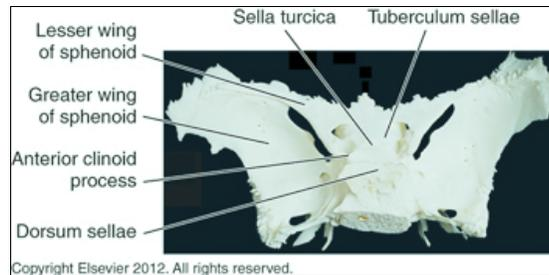

Copyright Elsevier 2012. All rights reserved.

*Sella turcica, in a posterior view of the sphenoid bone.*

**REVIEWED**

By Chris Tighe at 12:57 pm, Feb 29, 2016

[Home](#) | [Word Search](#) | [About Dorland's](#) | [Help](#) | [Contact Us](#)  
[Word of the Day](#) | [Product Registration](#)

Copyright © 2014, [Elsevier](#) (USA). All rights reserved.  
Read our [Terms and Agreements of Use](#) and our [Privacy Policy](#).  
For problems or suggestions regarding this service, please contact [Webmaster](#)